MINIMALLY INVASIVE MITRAL VALVE REPAIR SURGERY IN PATIENT WITH SYSTEMIC SCLEROSIS

Tran Thuy Nguyen^{2,3*+}, Long Hoang Luong¹⁺, Nguyen Cong Huu^{2,3+}, Do Anh Tien^{2,3}, Phan Thao Nguyen², Ngo Thanh Hung^{2,3}, Nguyen Hoang Nam^{2,3}, Nguyen The Binh^{2,3}, Ngoc Thanh Le^{2,3}

ABSTRACT

Cardiac involvement is an often fatal and underestimated complication in systemic sclerosis, but only few reports have been published on the surgical intervention of patients with cardiothoracic complication in patient with systemic sclerosis. We hereby present a case of severe mitral valve regurgitation due to infective endocarditis on patient with systemic sclerosis. The patient underwent mitral valve reconstruction and post-operative management of systemic sclerosis.

Keywords: systemic sclerosis, mitral valve regurgitation, infective endocarditis, mitral valve reconstruction.

INTRODUCTION

Systemic sclerosis (SSc) is a heterogeneous autoimmune disorder that affect multiple organ systems. The disease present with the pathogenic triad of vascular lesion, immune dysregulation and widespread fibrosis of multiple organs ¹. Cardiological involvement are frequently reported in SSc patient ranging from 20-30% up to 80% in a series of autopsy ²³. Mitral valve prolapse and regurgitation is often reported with incidence up to 60% though mostly asymptomatic and without severe hemodynamic consequences ⁴⁵. Only a few articles reported surgical intervention on SSc patient with cardiological involvement ⁶⁷. Thus, we hereby present a case of severe mitral valve regurgitation and infective endocarditis complication on patient with systemic sclerosis, with patient underwent mitral valve reconstruction and post-operative management of systemic sclerosis. The diagnosis, management and surgical consideration are further discussed in depth.

CASE REPORT

A 64-year-old male patient was admitted with severe mitral valve regurgitation and infective endocarditis. At admission, the patient presented with severe dyspnea; pulmonary hypertension; diffuse skin thickening especially fingers of both hands extending proximally (Figure 1); chest CT scan revealed large effusions (Figure 2). Systemic autoimmune disease was suspected however immediate resolve of cardiological complication was required before further therapy for autoimmune disease.

After thorough discussion and consideration, heart bypass surgery was carried out under general anesthesia. First, we open into

¹ Department of Allergy-Immunology and Dermatology, E hospital

² Department of Cardiovascular and Thoracic Surgery, Cardiovascular Center E Hospital

³ University of Medicine and Pharmacy, Vietnam National university Hanoi

⁺ These authors contributed equally to this work

^{*} Corresponding author: Nguyen Tran Thuy

Email: drtranthuyvd@gmail.com

Address: E Hospital, 87-89 Tran Cung, Hanoi, Vietnam, 10000 Vietnam National University, 114 Xuan Thuy, Hanoi, Vietnam, 10000 Received: 23 June 2021 Accepted: 02 July 2021

the left atrium through the septum. Upon close inspection of the mitral valve, both leaflets were thickened, large vegetation on anterior segment (A1) causing severed anterior segment chordae tendineae. mitral valve prolapse and regurgitation. Complete resection of the vegetation, vancomycin administration followed by artificial chordal reconstruction and mitral valve repair using mitral annuloplasty ring. The surgical procedures were uneventful, with microbiological testing return result of Staphylococcus aureus, the patient was continued on antibiotic therapy with vancomycin and gentamycin. At one-week post operation, with his heart condition stabilized, the patient was transfer to the department of Allergy-Immunology and Dermatology for diagnosis and management of systemic autoimmune disease.

The diagnosis was made based on the ACR-EULAR Criteria for Systemic Sclerosis. The patient presented with diffuse distribution of skin sclerosis, clear skin thickening of the fingers on both hands extending proximally, together with other criteria for diagnosis of Systemic Sclerosis, Raynaud's phenomenal; puffy fingers with finger tips ulcers and necrosis, abnormal autoantibody profile. After antibiotic therapy, we confirmed that there was no residual infection, therapy for SSc was initiated with hydroxychloroquine, corticosteroids and cyclophosphamide. The patient was discharged later in a stable condition.

DISCUSSION

Patient with SSc when presented with cardiac complication is often associated with unfavorable outcome due to the existing vascular lesion, immunological dysregulation and widespread fibrosis². Cardiological complication can manifest as the direct consequent of SSc or secondary due to pulmonary hypertension or nephrotic syndrome. Thus, it is often difficult to distinguish primary from secondary cardiological manifestation in SSc. Due to the combined vascular lesion, immune disorder and potential myocardial fibrosis in SSc, cardiac complication of mitral valve regurgitation in combination with infective endocarditis in this patient translate to a very poor prognosis which require timely intervention and aggressive therapy to resolve endocarditis and the underlying systemic sclerosis.

SSc also involve other immunological and systemic disorders including antiphospholipid syndrome which cause liver cirrhosis, pulmonary hyper tension, arterial and venous thromboses, all of which can further complicate the patient condition and increase morbidity and mortality ⁸.

Most patients with SSc, as with other autoimmune disorders underwent immunosuppressive therapy to control symptoms and slow down disease progression, which also increases risk of infection and tissue weakness which further complicate any surgical procedure 9 . Complication of intubation during surgical procedure include bleeding due to telangiectasias and regurgitation due to esophageal dysmotility ³. The range of motion of the mouth or neck is also reduced making it harder for the tracheal intubation. Due to the difficulty of tracheal intubation, some authors have described using thoracic epidural anesthesia in awake patient with SSc undergoing mitral valve replacement ¹⁰. Surgical intervention needs to follow a minimally invasive approach to reduce risk of complication in Systemic sclerosis,

where diffuse collagen deposition and myocardial fibrosis can obstruct tissue healing.

This case study, to our knowledge, is the first report of surgical intervention of mitral valve regurgitation due to infective endocarditis in patient which was later diagnosed with systemic sclerosis. The case report highlights the importance of careful consideration and of the timing surgical intervention, antibiotic therapy and subsequent suppression immune therapy for systemic autoimmune disorder. The patient requires longterm follow up to monitor SSc disease progression and any further cardiological complication.

DECLARATION

Declaration of conflicting interests

The author(s) declared no potential conflicts of interest with respect to the research, authorship, and/or publication of this article.

Informed consent

We have obtained the patient's consent to publish his images and clinical information for this study. No identifiable information was included in any form.

Funding

The author(s) received no financial support for the research, authorship, and/or publication of this article.

REFERENCES

- 1. Allanore Y, Simms R, Distler O, et al. Systemic sclerosis. *Nat Rev Dis Primers* 2015; 1: 15002.
- Follansbee WP. The cardiovascular manifestations of systemic sclerosis (scleroderma). *Current Problems in Cardiology* 1986; 11: 244–298.

- 3. Follansbee W, Miller T, Curtiss E, et al. A controlled clinicopathologic study of myocardial fibrosis in systemic sclerosis (scleroderma). *The Journal of rheumatology*.
- Marasini B, Massarotti M, Cossutta R. Scleroderma Heart Disease. Int J Immunopathol Pharmacol 2005; 18: 609–614.
- 5. Comens SM, Alpert MA, Sharp GC, et al. Frequency of mitral valve prolapse in systemic lupus erythematosus, progressive systemic sclerosis and mixed connective tissue disease. *The American Journal of Cardiology* 1989; 63: 369–370.
- Ungprasert P, Wannarong T, Panichsillapakit T, et al. Cardiac involvement in mixed connective tissue disease: A systematic review. *International Journal of Cardiology* 2014; 171: 326–330.
- Sponga S, Basso C, Ruffatti A, et al. Systemic sclerosis and aortic valve stenosis: therapeutic implications in two cases of aortic valve replacement: *Journal of Cardiovascular Medicine* 2009; 10: 560–562.
- 8. Zuo Y, Shi H, Li C, et al. Antiphospholipid syndrome: a clinical perspective. *Chinese Medical Journal* 2020; 133: 929.
- Goodman SM, Figgie MP, MacKenzie CR. Perioperative Management of Patients with Connective Tissue Disease. *HSS Jrnl* 2011; 7: 72–79.
- Picozzi P, Lappa A, Menichetti A. Mitral valve replacement under thoracic epidural anesthesia in an awake patient suffering from systemic sclerosis. *Acta Anaesthesiol Scand* 2007; 51: 644–644.

FIGURES

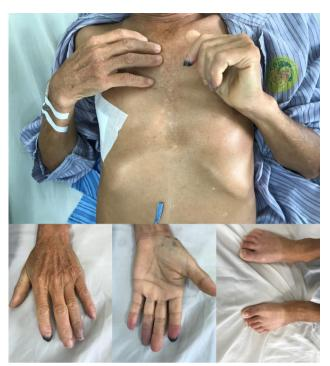

Figure 1: Patient's image post operation; Patient left hand present with Raynaud's phenomenal and II, IV-digit necrosis.

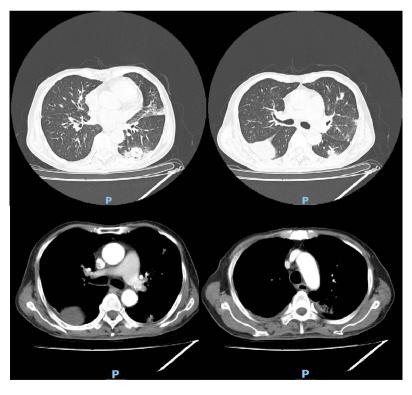

Figure 2: Chest Computed Tomography (CT)